- 7-year-old female presents to clinic to discuss a "hemangioma" present since birth
- The lesion fluctuates in size
 - swell when crying, angry, upside-down

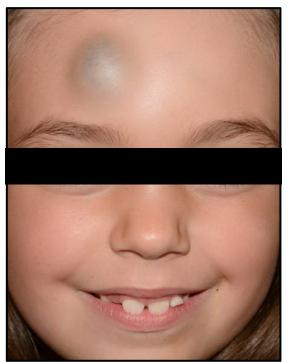

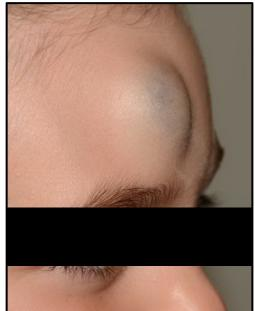





- 7-year-old female presents to clinic to discuss a "hemangioma" present since birth
- The lesion fluctuates in size
 - swell when crying, angry, upside-down
- U/S: Hypoechoic compressible spaces, no- to slow-flow.

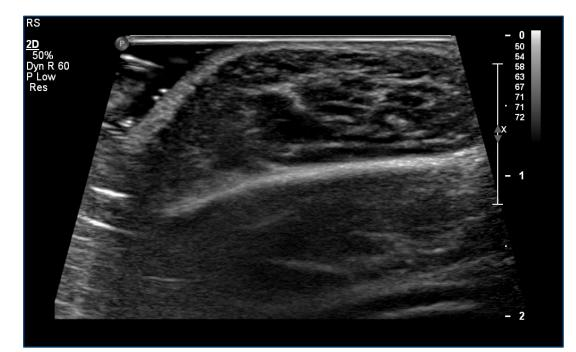

Page: 5 of 13



- 7-year-old female presents to clinic to discuss a "hemangioma" present since birth
- The lesion fluctuates in size
 - swell when crying, angry, upside-down
- U/S: Hypoechoic compressible spaces, no- to slow-flow.
- MRI: Protuberant lesion involving the superficial tissues.

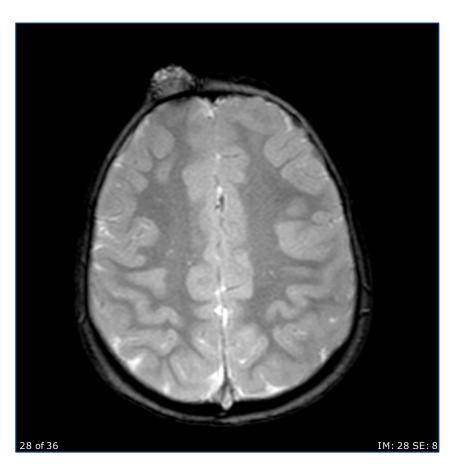





- 7-year-old female presents to clinic to discuss a "hemangioma" present since birth
- The lesion fluctuates in size
 - swell when crying, angry, upside-down
- U/S: Hypoechoic compressible spaces, no- to slow-flow.
- MRI: Protuberant lesion involving the superficial tissues.

LAB EVALUATION	RESULTS	
D-dimer	0.24	Normal
РТ	13	Normal
aPTT	27	Normal
Fibrinogen	340	Normal



Normal Vein

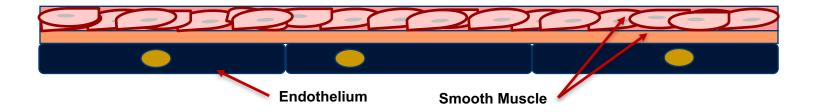







Venous Malformation

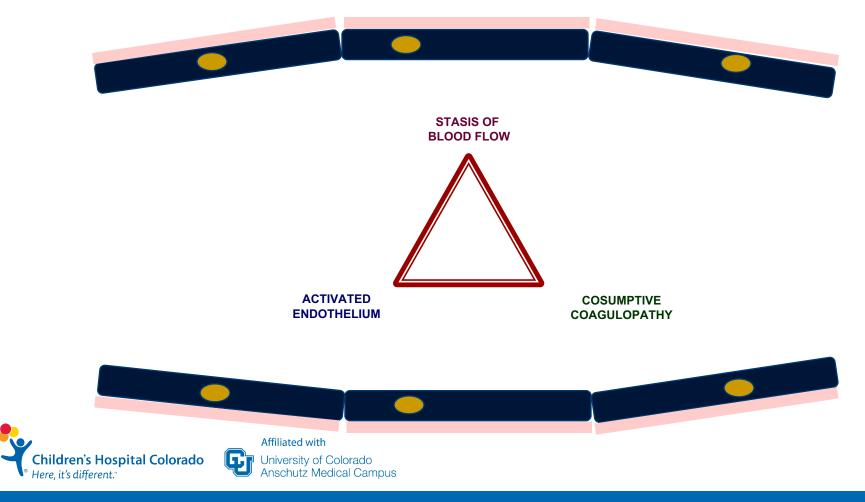

What is the proper diagnosis?

What are this child's therapeutic options?





7

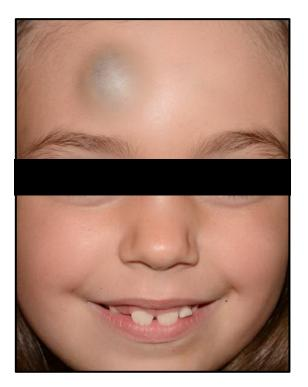

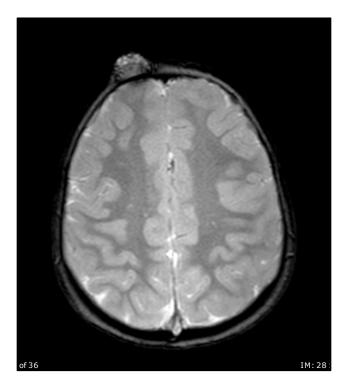





Should this patient receive periprocedural anticoagulation?





9

- 7-year-old female presents to clinic • to discuss a "hemangioma" present since birth
- The lesion fluctuates in size •
 - swell when crying, angry, upside-down
- U/S: Hypoechoic compressible • spaces, no- to slow-flow.
- MRI: Protuberant lesion involving the ٠ superficial tissues.

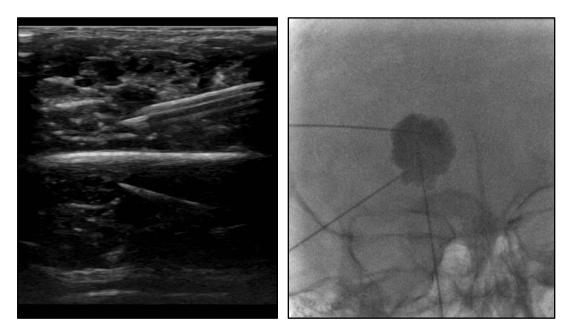

Bleomycin Sclerotherapy

Children's Hospital Colorado Here, it's different."

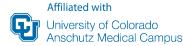

Page: 1 of 1

10